**Original Article** 

 Received
 : 20/09/2022

 Received in revised form
 : 21/10/2022

 Accepted
 : 01/11/2022

Keywords: Amoebic, Pyogenic, Liver Abscess, Pigtail Catheter Drainage, Percutaneous Needle Aspiration.

Corresponding Author: Dr. Rakesh Ranjan Swain, Email: drrakesh.swain19@gmail.com ORCID: 0000-0002-6930-1413

DOI: 10.47009/jamp.2022.4.5.50

Source of Support: Nil, Conflict of Interest: None declared

Int J Acad Med Pharm 2022; 4 (5); 245-248



# A RETROSPECTIVE STUDY ON PERCUTANEOUS PIGTAIL CATHETER DRAINAGE VERSUS PERCUTANEOUS NEEDLE ASPIRATION IN THE MANAGEMENT OF LIVER ABSCESS

Kedar Nath Nayak<sup>1</sup>, Bhanjan Kumar Meher<sup>2</sup>, Manoj Kumar Dehury<sup>3</sup>, Rakesh Ranjan Swain<sup>2</sup>

<sup>1</sup>Associate Professor, Department of General Surgery, Government Medical College & Hospital, Sundargarh, Odisha, India.

<sup>2</sup>Assistant Professor, Department of General Surgery, Bhima Bhoi Medical College & Hospital, Balangir, Odisha, India.

<sup>3</sup>Associate Professor, Department of Anatomy, Government Medical College & Hospital, Sundargarh, Odisha, India.

#### Abstract

**Background:** A liver abscess is a significant health problem in tropical countries. Management of liver abscesses comprises of suitable antibiotics and draining the abscess cavity. Now abscess drainage by percutaneous pigtail catheterization is gaining wide acceptance over percutaneous needle aspiration. In this study we studied the role of percutaneous pigtail catheter drainage and needle aspiration in the management of liver abscesses. Materials and Methods: This study was a retrospective analytical study conducted in a tertiary care centre in eastern India. Patients admitted with the diagnosis of liver abscess with age more than 18 years were included in this study. Patients were divided into three groups as per the treatment they received, Group I-Conservative management, Group II- Percutaneous needle aspiration, and Group III-Percutaneous pigtail catheter drainage. Result: A total of 96 patients with a liver abscess were analysed. There was male predominance (93.75%). Mean abscess volume in Group III (309.2±214.4 ml) was significantly higher when compared to Group I ( $128.4\pm73.8$ ml, p = 0.002) and Group II ( $182.2\pm130.2$ ; p = 0.003). In the treatment groups, the period of hospital stay and volume of residual abscess at the time of discharge did not have a statistically significant difference. Placement of pigtail catheter in case of abscesses with volume more than 150 ml shortened the hospital stay, whereas it increased the hospital stay in patients with abscess volume less than 150 ml. Conclusion: Percutaneous pigtail catheterization could be a better interventional modality for the management of liver abscess. It was concluded that the use of pigtail catheter in patients with liver abscess volume more than 150 ml improved the clinical outcome.

## **INTRODUCTION**

Liver is a major and vital organ of our body. A liver abscess is a collection of pus that occurs due to the entry of microorganisms either from hematogenous spread or by ascending infection through the biliary ductal system. The three common types of liver abscess are amoebic origin or pyogenic origin and sometimes mixed in nature. In developed countries, a mixed type of liver abscess is more prevalent while amoebic pathology is more common in tropical countries. In spite of the enhancement in cleanliness and the improvement of treatment methods, amoebic and pyogenic liver abscesses are an important cause of morbidity or mortality in the tropical and subtropical regions of the world.<sup>[1]</sup> The first approach in the management of a liver abscess is medical treatment in the form of antimicrobial therapy. About one-fifth of patients with liver abscesses remain refractory to antimicrobial therapy.<sup>[2]</sup> These refractory cases require radiology guided intervention. Presently, due to the liberal use of ultrasonography and computerized tomography scanning of the abdomen, early diagnosis and treatment of liver abscesses is possible.

Continuous catheter drainage in the form of Pigtail catheter drainage (PCD) and percutaneous needle aspiration (PNA) of abscesses are considered to be highly useful in large size abscesses, which are usually refractory to conservative antimicrobial therapy.<sup>[3]</sup> Obtained data encourages the trend towards the preferable use of continuous catheter

drainage in the form of pigtail catheterization for liver abscess management.<sup>[4]</sup> There is limited data regarding treatment recommendation based on abscess volume and cavity size. Our study concentrated on the role for antimicrobial treatment in the management of liver abscesses along with the need of intervention in the form of PCD or PCN with respect to the volume of abscess at hospital admission and discharge.

# **MATERIALS AND METHODS**

This is a retrospective analytical study conducted at a tertiary care hospital in eastern India. The study duration was March 2017 to March 2020. A total of 96 patients with a confirmed diagnosis of liver abscess were taken from the available record section of our institute.

All patients admitted with clinical features and USG abdomen findings of liver abscess, irrespective of sex and abnormality in liver function test (LFT) were included in this study. Exclusion criteria were patients with age less than 18 years, abnormal International Normalized Ratio (INR) of >1.5, ruptured liver abscess with the features of peritonitis and who refused to submit consent for invasive procedure. Data were collected in predesigned format regarding clinical features, possible risk factors, associated comorbidities, laboratory investigation finding, management strategies, and treatment outcomes.

Patients with positive serology for Entamoeba histolytica, with or without positive stool microscopy for trophozoites and cysts are regarded as of amoebic origin. Patients with positive for pus culture and/or blood culture for bacteria was regarded as bacterial or pyogenic origin. If both serology and culture were positive then the case was considered as mixed type. All patients on admission were put on empirical intravenous antibiotic in the form of Injection ceftriaxone 1 gm bid and Injection metronidazole 500 mg tid. Antibiotics were revised as per the culture sensitivity report or there was no response to initial treatment. Patients were divided into three groups based on treatment modalities they received during hospitalization. Group I comprised of cases who underwent conservative treatment in the form of intravenous antibiotics only, Group II consisted of patients who were subjected to percutaneous needle aspiration (PNA), and Group III consisted of patients who underwent pigtail catheter drainage (PCD). Duration in days to achieve clinical recovery in the form of relief of pain and fever were recorded. Patients were discharged only after improvement and the period of hospital stay in days were recorded for outcome evaluation.

#### **Statistical Analysis**

Data were evaluated using SPSS version 24 (IBM Corp., Armonk, NY). Continuous variables were mentioned as mean (± standard deviation); numeral

and percentages were mentioned for categorical variables. The help of analysis of variance (ANOVA) test was taken to find the statistical significance of continuous variables between different groups. Pearson's coefficient correlation and multiple logistic regression were utilized to find out the association between variables.

# RESULTS

A total of 96 patients with diagnosis of liver abscess were included in this study. The mean age of the study group was  $42.6 \pm 16.3$  years. The disease was found to be male predominant (93.75%). Alcoholism and tobacco smoking was found to be the most common associated risk factors. The most common presenting symptom was pain abdomen (85.4%) followed by fever (76.04%). Most patients presented with the clinical symptom of right upper quadrant pain. [Table 1].

picture of patients with a liver abscess					
Total No. of	Variables	Number (%)			
patients (n=96)					
Gender	Male	90 (93.75%)			
distribution	Female	6 (6.25%)			
Risk Factors	Alcoholic	60 (62.5%)			
	Smoking	58 (60.41%)			
	Diabetic	10 (10.41%)			
	Hypertension	6 (6.25%)			
Etiological agent	Amoebic	75 (78.12%)			
	Pyogenic	9 (9.37%)			
	Mixed	7 (7.29%)			
	Not known	5 (5.2%)			
Presenting	Pain abdomen	82 (85.41%)			
Symptoms	Fever	73 (76.04%)			
	Anorexia	65 (67.7%)			
	Nausea/vomiting	34 (35.41%)			
	Weight loss	43 (44.79%)			
Clinical Signs	Anemia (Hb<	8 (8.33%)			
-	10gm%)				
	Icterus	8 (8.33%)			
	Ascites	14 (14.58%)			
	Pleural effusion	32 (29.7%)			

Table 1: Gender, risk factor, etiology and clinicalpicture of patients with a liver abscess

The right lobe of liver was predominantly involved with abscess in 85.4% of cases, followed by both lobe involvement in 8.3% of cases. Multiple liver abscesses were encountered in 12.5% of cases. Etiology could be established in 91 (94.7%) patients with 78.1% being amoebic origin, 9.37% being pyogenic origin and 7.29% cases of mixed type. 5 patients (5.2%) were negative for both amoebic serology and pus culture.

All study population received antibiotic therapy. Out of 96 patients 12 (18.8%) patients were treated with percutaneous needle aspiration (PNA), and 53 (55.2%) patients underwent pigtail catheter drainage (PCD). The decision for conservative treatment or requirement of intervention i.e. PNA or PCD for the patient was made by the treating team and radiologist. Different variable and management data were compared and analyzed among three treatment groups [Table 2]. Mean abscess volume at admission in Group III ( $309.2 \pm 214.4$  ml) was significantly higher when compared to Group I ( $128.4 \pm 73.8$  ml; p=0.002) and Group II ( $182.2 \pm 130.2$ ; p=0.024), while there was no significant difference between Group I and Group II (p=0.27). The period of hospitalization and residual abscess volume during discharge did not vary remarkably between treatment groups [Table 2].

The association between the period of hospital stay and management strategies was further evaluated as per the volume of liver abscess at the time of hospital admission. This indicate that pigtail catheter drainage in abscess volume < 150 ml was associated with a significant increase in the duration of hospital stay (p = 0.011). But, pigtail catheter drainage in an abscess volume of 150-300 ml was not associated with an increase in the period of hospitalization [Figure 1].

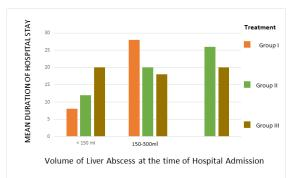

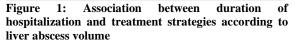

Fable 2: Comparisons of data between different treatment groups						
Parameters(Mean±SD)	Total (n=96)	Group I (n=25)	Group II (n=18)	Group III (n=53)	P value	
Age in Years	42.6±16.3	39.12±11.9	43.8±19.1	46.5±14.5	0.52	
Hospital Stay (Days)	17.9±10.7	14.5±13.8	16.8±8.3	$19.9 \pm 9.2$	0.21	
Hemoglobin (gm %)	$11.8 \pm 2.1$	12.8±2.0	11.6±1.8	10.9±1.8	0.004	
Total leucocyte Count (TLC)	14234±6198	14026±6308	11467±6040	16380±6234	0.15	
ESR	76.4±26.8	73.4±25.6	69.5±24.8	84.6±28.9	0.24	
C-Reactive Protein	128.2±85.3	132.8±106.9	125.7±63.9	128.6±82.4	0.97	
AST/SGOT	59.6±48.6	36.3±19.2	57.2±42.9	72.6±60.2	0.14	
ALT/SGPT	52.4±40.8	38.7±35.2	63.1±45.8	53.2±42.2	0.32	
Total Bilirubin	1.2±0.9	0.8±0.6	1.3±0.8	1.4±1.1	0.22	
Abscess Volume on admission day	232.5±193.2	128.4±73.8	182.2±130.2	309.2±214.4	0.002	
Abscess Volume on Discharge day	19.3±15.3	16.4±15.9	15.7±14.8	23.8±16.2	0.25	
Duration of Metronidazole treatment	23.2±8.2	20.6±8.2	24.1±8.2	25.2±8.8	0.28	

ESR- Erythrocyte sedimentation rate, AST- Aspartate aminotransferase, SGOT- Serum glutamic-oxaloacetic transaminase ALT- Alanine aminotransferase, SGPT- Serum Glutamic-pyruvic transaminase

# DISCUSSION

Liver abscess is a significant health problem in tropical countries. The common infective agents causing liver abscesses are Entamoeba histolytica (amoebic), bacteria (pyogenic), and Mycobacterium tuberculosis.<sup>[5]</sup> In tropical countries amoebic liver abscess is more frequent and their incidence is more than 50 million cases and 1 lakh deaths per year.  $\left[\frac{6,7,8}{2}\right]$ The right lobe of liver was predominantly involved with abscess in 85.4% of cases in this study, which was like previous studies.[6.9] Etiology could be established in 94.7% of patients, of which 78.12% were of amoebic origin. This condition was more common encountered in the younger patients, so prompt treatment is necessary to decrease the morbidity and mortality in this age group. Frequent presenting complaints of liver abscess are pain abdomen, fever, decreased appetite, and loss of weight.<sup>[10]</sup> Due to easy availability of ultrasonography which a non-invasive diagnostic modality, diagnosis of liver abscess has becomes simple. Still its effective management with antimicrobial therapy with/without percutaneous

intervention for early recovery is still a grey area. With the emergence of interventional radiology, percutaneous intervention in the form of PNA or PCD is favoured in the treatment of liver abscesses.<sup>[4,5]</sup> The mean abscess cavity volume was remarkably higher in Group III who were managed with PCD as compared to Groups I and II in this study. In spite of this, Group III patients had a similar duration of hospital stay and antibiotic therapy. There are some valuable randomized control trials to compare the efficacy of PCD and PNA.[1,11,12,13,14,15] with varying results. Out of them, three trials revealed PCD to be the preferred procedure for abscess drainage, and it is more efficacious if cavity size is more than 10 cm size.<sup>[1,11,14]</sup> Yu et al. resolved that difference in the duration hospital stay and clinical improvement when compared PCD vs PNA was insignificant in abscess size of around 5 cm.<sup>[12]</sup> But, Zerem and Hadzic et al. think that PNA is the preferred technique if the abscess cavity size is < 5cm size [13]. A meta-analysis by Cai YL et al. also concluded that PCD is more preferable than PNA [4]. The disadvantages of PNA are it require multiple attempts of aspiration in larger cavity size abscesses and there is risk of re-accumulation. We also evaluated the outcome of abscess cavity volume and management protocol on the duration of hospital stay. PCD was effective option for abscess drainage if the cavity volume was >150 ml. However, it was accompanied with rise in duration of hospital stay if carried out in abscess volumes <150 ml. Kulhari M et al. described better clinical result with PCD over PNA in the patients with roughly similar volumes of liver abscess (293±130 mL in the PCD group and 291±138 mL in the PNA group, P=0.925).<sup>[15]</sup> Rajak et al. also concluded that higher abscess volume was associated with decreased success of PNA.<sup>[10]</sup>

Many studies reported the comparison between conservative management and the percutaneous aspiration technique. Most of these studies were done before the extensive use of PCD for the liver abscesses. These studies demonstrated that PNA was more successful in higher abscess volume.<sup>[16,17,18]</sup> In our study, conservative treatment was comparable to PNA in relation to period of hospitalization and duration of antibiotics used, also the abscess volume was close in both groups (128.4 $\pm$ 73.8 vs 182.2 $\pm$ 130.2 ml, p = 0.25).

Complications of PCD were main issues in previous studies.<sup>[18]</sup> No significant complications were seen PCD patients in this study. The current studies also report that complication rates are not very different in PCD vs PNA in the treatment of liver abscesses.<sup>[19]</sup> PCD decreases abscess size and cavity volume rapidly and is associated with less complications than PNA.

Liver lobe involvement and causative organism were not found to affect the result of different management strategies in our study.

The limitations of our study were single center study, retrospective analysis and selection bias with respect to the preferential use of pigtail catheter in cases with large cavity abscess.

### CONCLUSION

Liver abscess is a male predominant disease seen in young to middle-aged males in tropical nations. Effective treatment in the form of drainage decreases the duration of antibiotics and length of hospitalization. With the emergence of interventional radio diagnosis, percutaneous pigtail catheter drainage has become a recommended decision for the management of liver abscesses. We concluded that the use of PCD as well as PNA, in patients with abscess volume >150 ml enhances the clinical outcome and decreases the disease-related morbidity. Pigtail catheterization was found to be a better intervention modality than percutaneous needle aspiration in patients with an abscess volume of more than 300 ml. Large randomized control trials with a definite protocol will be required for effective protocols on the management of liver abscess.

#### REFERENCES

- Singh S, Chaudhary P, Saxena N, Khandelwal S, Poddar DD, Biswal UC. Treatment of liver abscess: prospective randomized comparison of catheter drainage and needle aspiration. Ann Gastroenterol. 2013;26(4):332-339.
- Haider SJ, Tarulli M, McNulty NJ, Hoffer EK. Liver Abscesses: Factors That Influence Outcome of Percutaneous Drainage. AJR Am J Roentgenol. 2017;209(1):205-213. doi: 10.2214/AJR.16.17713.
- Kurland JE, Brann OS. Pyogenic and amebic liver abscesses. Curr Gastroenterol Rep. 2004;6(4):273-9. doi: 10.1007/s11894-004-0078-2.
- Cai YL, Xiong XZ, Lu J, Cheng Y, Yang C, Lin YX, Zhang J, Cheng NS. Percutaneous needle aspiration versus catheter drainage in the management of liver abscess: a systematic review and meta-analysis. HPB (Oxford). 2015;17(3):195-201. doi: 10.1111/hpb.12332.
- Kumar S, Midha NK, Ahari K, Kumar D, Gopalakrishnan M, Kumar B, et al. Role of Pigtail Catheter Drainage Versus Percutaneous Needle Aspiration in the Management of Liver Abscess: A Retrospective Analysis. Cureus. 2021;13(12):e20528. doi: 10.7759/cureus.20528.
- Ghosh S, Sharma S, Gadpayle AK, Gupta HK, Mahajan RK, Sahoo R, et al. Clinical, laboratory, and management profile in patients of liver abscess from northern India. J Trop Med. 2014;2014:142382. doi: 10.1155/2014/142382.
- Petri WA Jr, Haque R, Lyerly D, Vines RR. Estimating the impact of amebiasis on health. Parasitol Today. 2000;16(8):320-1. doi: 10.1016/s0169-4758(00)01730-0.
- Hughes MA, Petri WA Jr. Amebic liver abscess. Infect Dis Clin North Am. 2000;14(3):565-82, viii. doi: 10.1016/s0891-5520(05)70121-5.
- Miłek T, Ciostek P. Percutaneous treatment of liver abscess outcomes. Prz Gastroenterol. 2019;14(2):129-132. doi: 10.5114/pg.2019.85896.
- Mohsen AH, Green ST, Read RC, McKendrick MW. Liver abscess in adults: ten years experience in a UK centre. QJM. 2002;95(12):797-802. doi: 10.1093/qjmed/95.12.797.
- Rajak CL, Gupta S, Jain S, Chawla Y, Gulati M, Suri S. Percutaneous treatment of liver abscesses: needle aspiration versus catheter drainage. AJR Am J Roentgenol. 1998;170(4):1035-9. doi: 10.2214/ajr.170.4.9530055.
- Yu SC, Ho SS, Lau WY, Yeung DT, Yuen EH, Lee PS, et al. Treatment of pyogenic liver abscess: prospective randomized comparison of catheter drainage and needle aspiration. Hepatology. 2004;39(4):932-8. doi: 10.1002/hep.20133.
- Zerem E, Hadzic A. Sonographically guided percutaneous catheter drainage versus needle aspiration in the management of pyogenic liver abscess. AJR Am J Roentgenol. 2007;189(3):W138-42. doi: 10.2214/AJR.07.2173.
- Molton J, Phillips R, Gandhi M, Yoong J, Lye D, Tan TT, et al. Oral versus intravenous antibiotics for patients with Klebsiella pneumoniae liver abscess: study protocol for a randomized controlled trial. Trials. 2013;14:364. doi: 10.1186/1745-6215-14-364.
- Kulhari M, Mandia R. Prospective randomized comparative study of pigtail catheter drainage versus percutaneous needle aspiration in treatment of liver abscess. ANZ J Surg. 2019;89(3):E81-E86. doi: 10.1111/ans.14917.
- Zafar A, Ahmed S. Amoebic liver abscess: a comparative study of needle aspiration versus conservative treatment. J Ayub Med Coll Abbottabad. 2002;14(1):10-2.
- Kale S, Nanavati AJ, Borle N, Nagral S. Outcomes of a conservative approach to management in amoebic liver abscess. J Postgrad Med. 2017;63(1):16-20. doi: 10.4103/0022-3859.191004.
- Musa O, Khan MF, Shukla BN, Ansari NA, Rathore B. A comparative study of conservative management versus ultrasound-guided aspiration of small amoebic liver abscess. Era J Med Res 2020;7:165-71.
- Mukhopadhyay M, Saha AK, Sarkar A, Mukherjee S. Amoebic liver abscess: presentation and complications. Indian J Surg. 2010;72(1):37-41. doi: 10.1007/s12262-010-0007-6.