International of Academic Medicine and Pharmacy



Case report

Association of Communicating Extralobar Bronchopulmonary Sequestration with Intralobar Sequestration in a Patient Who had Anal Atresia**

İbrahim Karaman^{1*}, Selma Uysal Ramadan², Ayşegül Zenciroğlu³, Özlem Balcı⁴, Ayşe Karaman⁵

1,4,5; University of Health Sciences Turkey, Ankara Dr Sami Ulus Maternity and Children Health and Research Application Center, Departments of Pediatric Surgery, Ankara, Turkey

² University of Health Sciences Turkey, Ankara Keçiören Training and Research Hospital, Department of Radiology, Ankara, Turkey

^{3;} University of Health Sciences Turkey, Ankara Dr Sami Ulus Maternity and Children Health and Research Application Center, Departments of Neonatology, Ankara, Turkey

ORCID: 0000-0001-7490-4158, 0000-0002-3653-7892, 0000-0002-3488-4962, 0000-0002-4926-5451, 0000-0001-6860-1222

Article info

:16.06.2020 Received Received in revised form : ·10.09.2020 Accepted Available online :05.01.2021

Keywords

Pulmonary sequestration Anal atresia Bronchopulmonary foregut malformation Newborn

Abstract; Bronchopulmonary sequestration is an uncommon anomaly in children. It is characterized by nonfunctioning pulmonary tissue that is not connected to the normal tracheobronchial tree, and its blood supply derived from a systemic arterial source. A 2900-gram male term baby was referred to our clinic with the diagnosis of anal atresia. A diverting sigmoidostomy was performed. He was started to oral feeding on the second postoperative day, but patient's general condition was impaired and right lower lobe pneumonia was documented on chest X-ray. A thoracic CT scan demonstrated multiple cysts and pneumonic consolidation, which indicated abscess at right lower lobe. The thoracic CT scan also showed bronchus like structure, which was entering to the esophagus. An esophagogram showed a fistula from distal esophagus to the right lower lobe of the lung. At thoracotomy, a connection between the right lower lobe of the lung and distal of the esophagus by its bronchus was noted. An anomalous artery was found, originating from thoracic aorta. The fistula was divided from esophagus and right lower lobectomy was performed. Also basal region of the right middle lobe were not inflated with ventilation and congested with a clear demarcation from normal appearing lung. This situation was evaluated as an intralobar sequestration and resection was performed. We present here association of communicating extralobar sequestration with intralobar sequestration in a patient who had anal atresia. To the best of our knowledge this combination has never been reported before

INTRODUCTION

Bronchopulmonary sequestration (BPS) is an uncommon A 2900-gram male term baby, born through spontaneous anomaly in children. It is characterized by nonfunctioning vaginal delivery to a mother of 22 years of age in the first pulmonary tissue that is not connected to the normal pregnancy was referred to our clinic with the diagnosis of anal tracheobronchial tree, and its blood supply derived from a atresia. Anal atresia and right nonpalpable testis were detected systemic arterial source ¹.

extralobar (eBPS) and intralobar (iBPS) types. eBPS is malformation. The abdominal ultrasound and echocardiogram completely separate from the normal lung and invested by its were normal. own visceral pleura. eBPS is more common on the left side and most of them are found in the left costophrenic angle. iBPS is up period of the patient, oral feeding related recurrent incorporated within the normal surrounding lung and there isn't pulmonary infections was developed. A chest radiograph any anatomic plane of clevage between the sequestered and the showed necrotizing pneumonia on the right lower lobe. A normal pulmonary parenchyma and most of them are found at thoracic CT scan demonstrated multiple cysts and pneumonic the posterior basal segments of the lower lobes 1,2,3 .

We present here association of communicating eBPS with was entering to the eosophagus. An eosophagogram showed a iBPS in a patient who had anal atresia. To our knowledge this fistula from distal eosophagus to the right lower lobe of the combination has never been reported before.

Case report

on physical examination. Meconium was observed at external Bronchopulmonary sequestrations are subdivided into urinary meatus and invertogram showed high type anorectal

A diverting colostomy was performed. In the follow consolidation, which indicated abscess at right lower lobe. The The coexistence of eBPS and iBPS is extremely rare². thoracic CT scan also showed bronchus like structure, which lung (Figure 1).

*Corresponding author: Ibrahim Karaman, E-mail; ibrahimkaraman@hotmail.com, http://dx.doi.org/10.29228/jamp.44262 **; Presented at the XIIth Balkan Congress of Radiology, October 16-19, 2014, İstanbul, Turkey

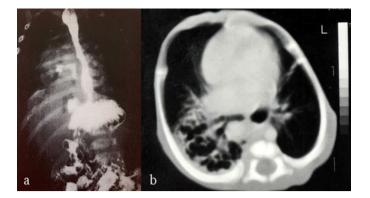

Figure 1: (a) An upper gastrointestinal contrast study showing an esophageal bronchus, (b) A thoracic CT scan demonstrated multiple cysts and pneumonic consolidation, which suggested that abscess. The thoracic CT scan also showed bronchus like structure was entering the esophagus.

distal esophagus by its bronchus. Esophageal bronchus of the sepsis. sequestrated right lower lobe was divided into two branches in

the lobe, as seen in the thorax CT. An anomalous artery was found, originating from thoracic aorta. The fistula was divided from esophagus and right lower lobectomy was performed. Microscopic examination of the eBPS revealed that pulmonary parenchyma was normal except the multiple spaces, which were filled by purulent material. Also basal region of the right middle lobe were not inflated with ventilation and congested with a clear demarcation from normal appearing lung (Figure 2). A large vessel feeding to the mass was detected but its origin could not be identified. This situation was evaluated as an iBPS and resection was performed. In the pathologic examination, normal pulmonary parenchyma, which had no He was operated when he was 27 days old. At thoracotomy, the communication with tracheobronchial tree, was demonstrated. right lower lobe of lung was sequestrated and connected to the The patient died on postoperative seventh day due to Klebsiella

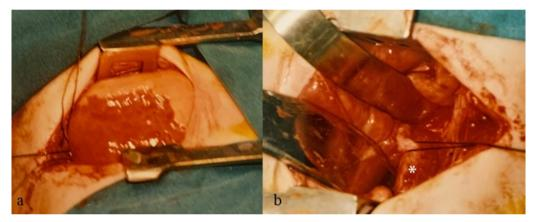

Figure 2: (a) Basal region of the right middle lobe were congested with a clear demarcation from normal appearing lung. (b) Intraoperative view of esophageal bronchus (suspended with silk suture), which provides the link between bronchopulmonary sequestration and esophagus (*).

DISCUSSION

the patients and eighty per cent of affected patients are boys³. from the surrounding thoracic mesenchymal tissue. Additional anomalies such as diaphragmatic hernia, pectus and an eBPS is occur⁵. excavatum, congenital heart disease, esophageal atresia, foregut duplications and vertebral anomalies were reported indicates that iBPS is an acquired one. According to this from 15 to 60 % of patients ^{1,3}. Most iBPS are found within the theory, bronchial obstruction caused by aspiration or basal segments of lower lobe, with two third occur at the left inflammation is leads to formation of iBPS. It was claimed that side. Associated anomalies are rarely reported with iBPS¹.

the sequestration. The most widely accepted theory is that an circulation. However, as in our case, neonatal cases suggest accessory lung bud arises from foregut is separate from the congenital origin⁶.

normal lung and becomes a pulmonary sequestration and this eBPS occur on the left costophrenic sulcus from 80 to 90 % of accessory lung bud keeps its systemic blood supply derived If The sequestrated lung tissue can also present at sequestrated lung bud forms before the development of pleura, intradiaphragmatic or subdiaphragmatic location⁴. A large it becomes an iBPS. If the accessory bud forms after the number of anomalies associated with eBPS have been reported. development of pleura, it becomes invested by its own pleura

But, there are some theories about iBPS, which chronic infection occluding the pulmonary artery and this There are several theories about the development of situation is leading to neovascularization from the systemic Both iBPS and eBPS may communicate with the 2. eosophagus or the stomach and this situation is called by communicating bronchopulmonary foregut malformation ⁴. This communication may lead infection of the sequestrated ³. lung, which causes symptoms early period as our patient.

The association of iBPS with eBPS is extremely rare. We presented here association of communicating eBPS with iBPS and anal atresia. To the best of our knowledge this combination has never been reported.

Conflict of interest

There is no conflict of interest among the authors of the article.

REFERENCES

 Laje P, Flake AW. Congenital bronchopulmonary malformations. In: Holcomb III GW, Murphy JP, St. Peter SD, editors. Holcomb and Ashcraft's Pediatric Surgery. Philadelphia: Elsevier, p. 348-360; 2020.

- Shibli M, Connery C, Shapiro JM. Intralobar and extralobar bronchopulmonary sequestration complicated by Nocardia asteroides infection. *South Med J.* 2003; 96(1):78-80.
- . Schulman MH. Cyst and cystlike lesions of the lung. *Radiol Clin North Am* 1993; 31(3): 631-649.
- Bratu I, Flageole H, Chen MF, Di Lorenzo M, Yazbeck Laberge JM. The multiple facets of pulmonary sequestration. *J Pediatr Surg* 2001; 36:784-790.
- Devine PC, Malone FD. Noncardiac thoracic anomalies. *Clin Perinatol* 2000; 27(4):865-899.
- Serrano A, Santonja C, Calderon JA, Ruiz-Lopez MJ, Minguez A. Intralobar pulmonary squestration as the cause of neonatal respiratory distress. *Arch Bronconeumol* 1996; 32(6):310-312.